

Paradoxical Air Embolism Without Patent Foramen Ovale During Craniotomy in the Sitting Position

Georgios A. Maragkos¹, Justin Davanzo², S M. Roberts⁵, Brad E. Zacharia⁴

1. Neurosurgery, Beth Israel Deaconess Medical Center, Boston, USA 2. Neurosurgery, Penn State Milton S. Hershey Medical Center, Hershey, USA 3. Anesthesiology, Penn State Milton S. Hershey Medical Center, Hershey, USA 4. Neurosurgery, Penn State Health Milton S. Hershey Medical Center, Hershey, USA

Corresponding author: Justin Davanzo, jdavanzo@pennstatehealth.psu.edu

Abstract

Craniotomy in the sitting position entails risk for venous air embolism (VAE). A 50-year-old male underwent pineal region mass resection through a sitting position craniotomy. Intraoperative transesophageal echocardiography confirmed the absence of intracardiac shunt. During craniotomy, VAE was noted inside the patient's right heart, leading to hemodynamic instability. After repositioning to the supine position, significant crossover of air into the left heart was noted. Postoperatively, multiple small embolic strokes were noted. Patients who undergo craniotomy in the sitting position and are not found to have a patent foramen ovale (PFO) are not free of risk for paradoxical air embolism (PAE).

Categories: Neurosurgery

Keywords: venous air embolism, patent foramen ovale, paradoxical air embolism

Introduction

The sitting position is utilized when performing craniotomies on lesions in select locations but entails a risk of venous air embolism (VAE). In previous reports, this incidence has ranged anywhere from 9.3% to 76% [1-4]. In patients with a patent foramen ovale (PFO) or other intracardiac right-to-left shunts, there is an additional risk for paradoxical air embolism (PAE), which can result in end organ damage. We present a case of a patient undergoing a supracerebellar-infratentorial resection of a pineal tumor in the sitting position who developed a PAE, despite no evidence of PFO on pre-operative and intraoperative testing. This resulted in significant, albeit transient, neurologic deficits. Physiologic and technical considerations are discussed in hopes of providing a management paradigm to prevent and mitigate the effects of PAE.

Case Presentation

A 50-year-old Hispanic male was admitted with a three-day history of progressively worsening headaches. Computed tomography (CT) and magnetic resonance imaging (MRI) identified a pineal region mass measuring 3.5 x 2 x 3 cm (Figure 1).

Received 02/26/2019
Review began 03/19/2019
Review ended 03/26/2019
Published 04/01/2019

© Copyright 2019

Maragkos et al. This is an open access article distributed under the terms of the Creative Commons Attribution License CC-BY 3.0., which permits unrestricted use, distribution, and reproduction in any medium, provided the original author and source are credited.

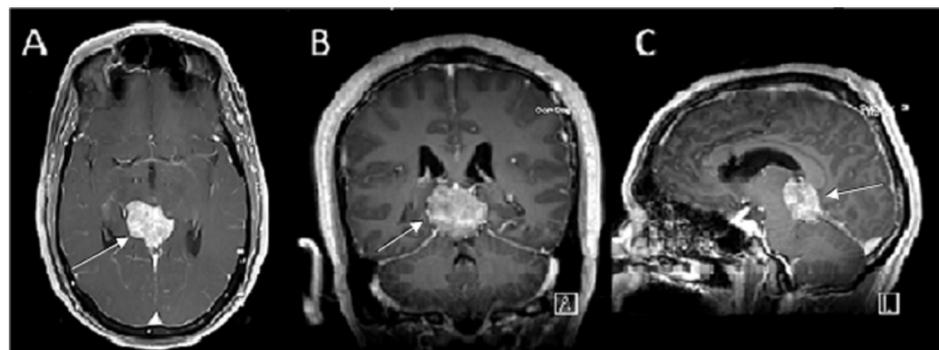

FIGURE 1: Gadolinium enhanced T1-weighted pre-operative magnetic resonance imaging (MRI) with (A) axial, (B) coronal and (C) sagittal view showing a homogeneously enhancing lesion, the region of the pineal gland.

A supracerebellar infratentorial approach in the sitting position was planned for resection of the pineal

How to cite this article

Maragkos G A, Davanzo J, Roberts S M, et al. (April 01, 2019) Paradoxical Air Embolism Without Patent Foramen Ovale During Craniotomy in the Sitting Position. Cureus 11(4): e4355. DOI 10.7759/cureus.4355

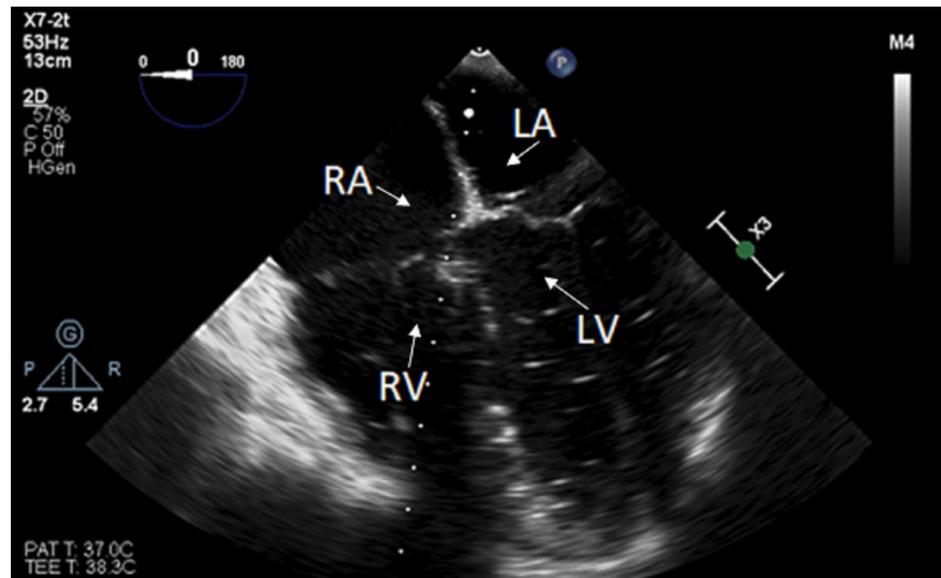

FIGURE 3: Intraoperative transesophageal echocardiogram, mid-esophageal 4-chamber view showing entrainment of air into the left-sided chambers despite a lack of intracardiac shunts identified.

RA: Right Atrium; LA: Left Atrium; RV: Right Ventricle; LV: Left Ventricle.

This finding led to a presumptive diagnosis of right-to-left transpulmonary arteriovenous shunting allowing transmission of air during the transition to the supine position, solidified by increases in left atrial air during a Valsalva maneuver. The patient remained in the supine position until the left ventricle was free of air. A norepinephrine infusion was initiated to maintain a mean arterial pressure greater than 80 mm Hg. After the patient was stabilized, a discussion was made about continuing with the operation. Electroencephalography (EEG), motor-evoked potentials and somatosensory-evoked potentials remained stable. Considering the patient's worsening pre-operative condition, the decision was made to proceed with the case. The patient was returned to the sitting position and the planned surgical procedure was completed resulting in gross total resection of the pineal mass (histologic diagnosis of pineal parenchymal tumor of intermediate differentiation).

Postoperatively, the patient remained intubated and underwent a CT scan of the head, which revealed air inside the ventricular system and the superior sagittal sinus. He was admitted to the neurological intensive care unit (ICU). On post-operative exam, upward gaze palsy, right gaze preference, left neglect and left hemiplegia were observed. CT angiography and perfusion showed no perfusion mismatch, but subsequent MRI of the brain showed acute cortical infarcts in the right frontal and parietal lobes involving the pre- and postcentral gyri (Figure 4).

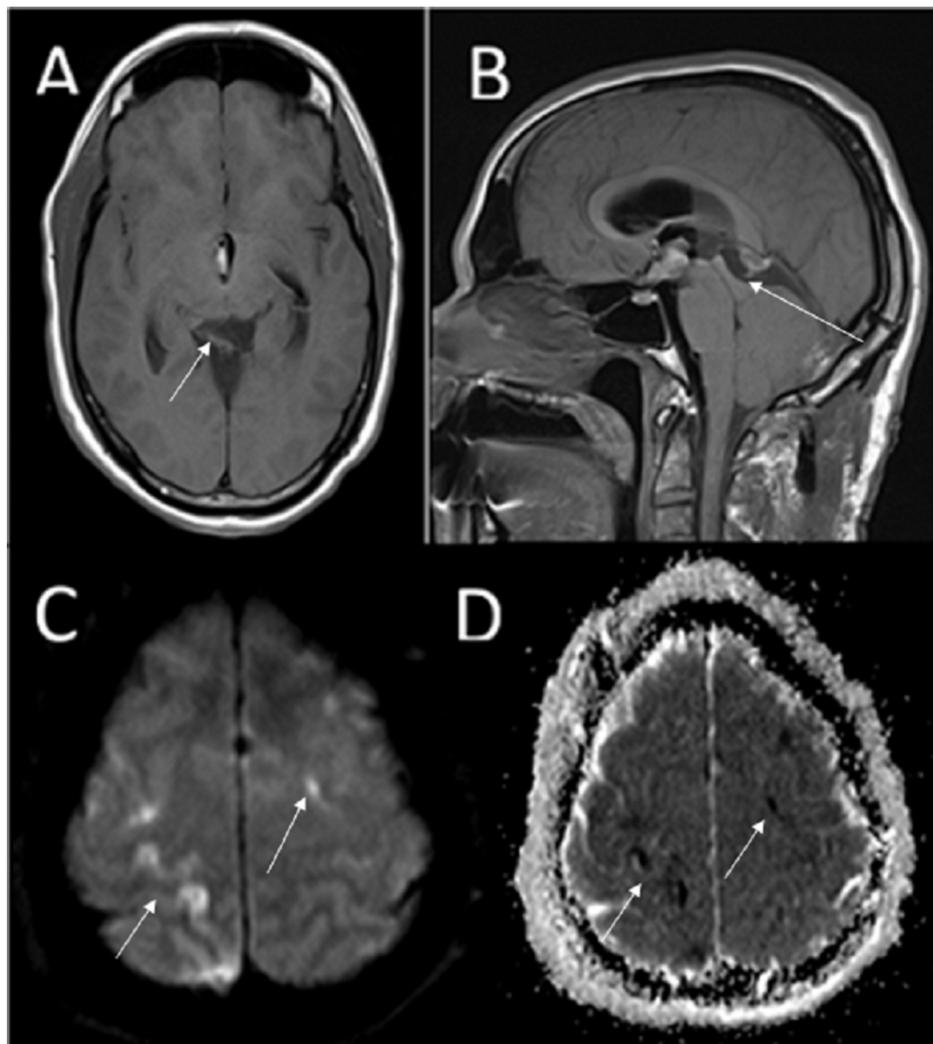

FIGURE 4: Post-operative magnetic resonance imaging (MRI). (A) Axial T1-weighted image and (B) sagittal T1-weighted image showing resection of the pineal lesion. (C) Diffusion-weighted imaging showing areas of restricted diffusion in the right and left frontal lobes and (D) the corresponding apparent diffusion coefficient (ADC) map confirming this finding. We were unable to obtain contrast-enhanced imaging secondary to patient condition.

There were also small acute infarcts in the left frontal lobe and the vermis. Systolic blood pressure was maintained between 100 and 160 mm Hg. The patient was evaluated for possible seizure activity with continuous EEG which was negative. The patient was successfully extubated and placed on a nonrebreather mask for 24 hours to speed resolution of his pneumocephalus. Over the following days, his left-sided weakness and neglect resolved completely. He was discharged to an inpatient rehabilitation facility with upward gaze palsy, but otherwise intact on POD six.

Discussion

To the authors' knowledge, this is the first report of a patient developing transient neurological deficits due to VAE in the absence of an intracardiac right-to-left shunt during a sitting position craniotomy. This highlights the potential of large-volume venous air emboli to cross over to the systemic circulation and cause PAE resulting in infarction. Patients with a PFO are at risk for PAE when placed in the sitting position, therefore routine preoperative evaluation with TTE and TEE is recommended [4]. According to the available literature, the bubble test that was utilized during the TEE has a sensitivity of 89.2% and a specificity of 91.4% [5].

PAE is extremely rare when no intracardiac shunt has been identified, but has been reported following non-

neurosurgical cases [6-8]. In 2012, Schlundt et al. reported a case of left ventricular air crossover in the absence of a PFO in a neurosurgical patient undergoing resection of a cerebellopontine angle lesion in the sitting position [9]. In that case, the patient was immediately placed supine and the operation was completed in the lateral position. No neurological sequelae were observed. In our case, after the VAE cleared, we reverted to the sitting position and no further VAEs were identified. However, the patient experienced PAE with transient neurologic deficits.

Several possible explanations have been previously postulated, regarding passage of air emboli to the arterial circulation in the absence of a detectable intracardiac shunt. Transpulmonary passage of air is one of the proposed theories. Alternatively, hyperdynamic circulation in the presence of high alveolar-arterial partial oxygen pressure may facilitate opening of nascent intrapulmonary shunts [10]. Moreover, pulmonary capillaries are capable of filtering small amounts of air from the circulation to the alveoli. Substantial volumes of air, however, may eventually cause functional occlusion of the pulmonary capillaries and increased pulmonary arterial pressure, resulting in the passage of air into the systemic circulation [11-13]. Hypoxia has also been proposed as a mechanism to recruit intrapulmonary shunting. It has been shown that breathing 100% oxygen for one to two minutes can substantially decrease or eliminate intrapulmonary shunting for a period of time [14]. Therefore, it is postulated that a higher FiO₂ during craniotomies in the sitting position may be utilized to help decrease the risk for PAE. Lastly, retrograde air ascension into the cerebral venous system is another possible mechanism of cerebral VAE in the absence of a PFO [15].

Interestingly, while our patient developed detectable air in the right atrium as soon as the craniotomy was performed, it was not until he was repositioned to the supine position that left ventricular air was noted. In the sitting position, there is higher perfusion of the lung bases compared to the apices. However, when placed in the supine position, perfusion of the apices is restored, and any potential underlying arteriovenous shunting becomes clinically relevant. Additionally, in the sitting position, air is trapped rostrally inside the right atrium; when moved to the supine position, the trapped air moves ventrally to the right ventricle, resulting in a higher air load finding passage through the pulmonary circulation.

Conclusions

The case presented here illustrates the surgical and anesthesiologic considerations for craniotomy in the sitting position in the absence of a PFO on preoperative echocardiography. Such patients are not free of risk for PAE, which may occur in cases of large air load in the pulmonary circulation and during repositioning to the supine position. Here we emphasize the use of intraoperative TEE monitoring to immediately identify VAE, placement of central venous catheter in the right atrium to attempt aspiration of such air, and high FiO₂ to avoid hypoxia and minimize potential intrapulmonary shunting. The possibility of pulmonary arteriovenous fistulas should also be considered. Identification of significant air load in the pulmonary circulation or frank PAE should prompt wound irrigation and transfer to the supine position to protect against further entrainment of air. While our patient did suffer from a temporary neurological deficit, no permanent deficits were noted.

Additional Information

Disclosures

Human subjects: Consent was obtained by all participants in this study. **Conflicts of interest:** In compliance with the ICMJE uniform disclosure form, all authors declare the following: **Payment/services info:** All authors have declared that no financial support was received from any organization for the submitted work. **Financial relationships:** All authors have declared that they have no financial relationships at present or within the previous three years with any organizations that might have an interest in the submitted work. **Other relationships:** All authors have declared that there are no other relationships or activities that could appear to have influenced the submitted work.

References

1. Losasso TJ, Black S, Muzzi DA, Michenfelder JD, Cucchiara RF: Detection and hemodynamic consequences of venous air embolism. Does nitrous oxide make a difference?. *Anesthesiology*. 1992, 77:148-152.
2. Bithal PK, Pandia MP, Dash HH, Chouhan RS, Mohanty B, Padhy N: Comparative incidence of venous air embolism and associated hypotension in adults and children operated for neurosurgery in the sitting position. *Eur J Anaesthesiol*. 2004, 21:517-522.
3. Papadopoulos G, Kuhly P, Brock M, Rudolph KH, Link J, Eylich K: Venous and paradoxical air embolism in the sitting position. A prospective study with transoesophageal echocardiography. *Acta Neurochir (Wein)*. 1994, 126:140-143.
4. Feigl GC, Decker K, Wurms M, Krschek B, Ritz R, Unertl K, Tatagiba M: Neurosurgical procedures in the semisitting position: evaluation of the risk of paradoxical venous air embolism in patients with a patent foramen ovale. *World Neurosurg*. 2014, 81:159-164. [10.1016/j.wneu.2013.01.003](https://doi.org/10.1016/j.wneu.2013.01.003)
5. Mojaddidi MK, Bogush N, Caceres JD, Msaouel P, Tobis JM: Diagnostic accuracy of transesophageal echocardiogram for the detection of patent foramen ovale: a meta-analysis. *Echocardiography*. 2014, 31:752-758. [10.1111/echo.12462](https://doi.org/10.1111/echo.12462)
6. Badenoch A, Srinivas C, Al-Adra D, Selzner M, Wasowicz M: A case report of paradoxical air embolism caused by intrapulmonary shunting during liver transplantation. *Transplant Direct*. 2017, 3:e134. Accessed:

March 30, 2019: <https://insights.ovid.com/crossref?an=01845228-201703000-00010>.

[10.1097/TXD.0000000000000651](https://doi.org/10.1097/TXD.0000000000000651)

7. Mishra R, Reddy P, Khaja M: Fatal cerebral air embolism: a case series and literature review . *Case Rep Crit Care*. 2016, 2016:4. [10.1155/2016/3425321](https://doi.org/10.1155/2016/3425321)
8. Kawahara T, Hagiwara M, Takahashi H, et al.: Cerebral infarction by paradoxical gas embolism during laparoscopic liver resection with injury of the hepatic vessels in a patient without a right-to-left systemic shunt. *Am J Case Rep*. 2017, 18:687-691.
9. Schlundt J, Tzanova I, Werner C: A case of intrapulmonary transmission of air while transitioning a patient from a sitting to a supine position after venous air embolism during a craniotomy. *Can J Anaesth*. 2012, 59:478-482. [10.1007/s12630-012-9680-1](https://doi.org/10.1007/s12630-012-9680-1)
10. Berk JL, Hagen JF, Tong RK, Levy ML, Martin PJ: The role of adrenergic stimulation in the pathogenesis of pulmonary insufficiency. *Surgery*. 1977, 82:366-372.
11. Butler BD, Hills BA: Transpulmonary passage of venous air emboli . *J Appl Physiol*. 1985, 59:543-547. [10.1152/jappl.1985.59.2.543](https://doi.org/10.1152/jappl.1985.59.2.543)
12. Rozin AP: Arterio-venous shunts or low oxygen utilization?. *Hum Exp Toxicol*. 2010, 29:141-144. [10.1177/0960327109357216](https://doi.org/10.1177/0960327109357216)
13. Perrett EA, Brigham KL, Meyrick B: Continuous air embolization into sheep causes sustained pulmonary hypertension and increased pulmonary vasoreactivity. *Am J Pathol*. 1988, 132:444-454.
14. Lovering AT, Stickland MK, Amann M, Murphy JC, O'Brien MJ, Hokanson JS, Eldridge MW: Hyperoxia prevents exercise-induced intrapulmonary arteriovenous shunt in healthy humans. *J Physiol*. 2008, 586:4559-4565. [10.1113/jphysiol.2008.159350](https://doi.org/10.1113/jphysiol.2008.159350)
15. Wong SS, Kwaan HC, Ing TS: Venous air embolism related to the use of central catheters revisited: with emphasis on dialysis catheters. *Clin Kidney J*. 2017, 10:797-805. [10.1093/ckj/sfx064](https://doi.org/10.1093/ckj/sfx064)