

Stenotrophomonas maltophilia Endocarditis of an Implantable Cardioverter Defibrillator Lead

Mohan Satish¹, Muhammad Adil Mumtaz¹, Marvin J. Bittner¹, Carrie Valenta²

1. Internal Medicine, Creighton University Medical Center, Omaha, USA 2. Hospital Medicine, Creighton University Medical Center, Omaha, USA

Corresponding author: Mohan Satish, msa69167@creighton.edu

Abstract

Stenotrophomonas maltophilia (*S. maltophilia*) is a nosocomial pathogen and a rare cause of infective endocarditis (IE). Given the intrinsic resistance to many classes of antibiotics, IE due to *S. maltophilia* carries significant morbidity and mortality among the cases described. Prompt identification of risk factors, particularly the use of medical devices, is necessary for the timely identification of this organism and prompt medical management. We report a case of an implantable cardioverter defibrillator (ICD) lead associated IE due to *S. maltophilia* and discuss the diagnosis, treatment and outcomes in relation to existing evidence.

Categories: Cardiology, Internal Medicine, Infectious Disease

Keywords: s. maltophilia, infective endocarditis, nosocomial

Introduction

Stenotrophomonas maltophilia (*S. maltophilia*) is an aerobic, Gram negative bacillus and opportunistic pathogen. *S. maltophilia* has been mainly associated with nosocomial infections from contaminated medical equipment (e.g., central venous or urinary catheters, mechanical ventilators) or recent surgery [1-3]. Its growing emergence within the immunocompromised population has been of concern given that it is resistant to several classes of antibiotics [4-6]. While typically *S. maltophilia* has been associated with bacteremia and pneumonia, infective endocarditis (IE) is quite rare and associated with significant morbidity and mortality among the 45 reported cases known to date worldwide [4,7-9]. Specifically, implantable cardioverter defibrillator (ICD) or pacemaker-IE due to *S. maltophilia* has only been reported in one of these cases [10]. Here, we describe a case of ICD lead-IE due to *S. maltophilia* in the setting of a patient with end stage renal disease (ESRD) with need for a permanent dialysis catheter.

Case Presentation

A 53-year-old African-American woman with ESRD was transferred from dialysis clinic to the emergency room (ER) for evaluation of non-radiating and dull epigastric pain for two weeks associated with fever and chills during hemodialysis (HD). Three months ago, she was hospitalized and treated for *Streptococcus pneumoniae* and *Enterobacter cloacae* bacteremia. A year ago she was treated for *S. maltophilia* bacteremia secondary to an infected dialysis catheter. Past medical history was also significant for hypertension, atherosclerotic vascular disease pending elective coronary artery bypass graft (CABG) surgery, and sudden cardiac arrest followed by ICD placement. With the current presentation, both blood and catheter cultures obtained at the dialysis clinic were positive for *S. maltophilia*, prompting her subsequent arrival to the emergency room. She presented with a continuation of fever and chills, as well as tachycardia and episodic hypotension. She was noted to have mild epigastric tenderness. There was no surrounding erythema, discharge, or tenderness noted around the tunneled dialysis catheter on the right anterior chest. Initial workup showed elevated troponin and procalcitonin. Chest X-ray findings were suggestive for left lower lobe pneumonia. Within the ER, the patient's hypotension resolved with fluid resuscitation and intravenous levofloxacin therapy was started with blood cultures drawn.

Cardiology was consulted for persistent elevation of troponins and it was presumed secondary to impaired clearance in ESRD. Transthoracic echocardiography (TTE) was done to evaluate for endocarditis given the presentation of bacteremia and fevers. TTE revealed artifact noted on an abandoned ICD lead in the right heart concerning for possible vegetation. Repeat blood cultures were positive for *S. maltophilia* and the patient was continued on levofloxacin. Infectious Diseases was consulted and as per their recommendation the infected tunneled dialysis catheter was removed on the 2nd day of the hospitalization (DOH). The patient continued to be febrile despite levofloxacin therapy and a transesophageal echocardiogram (TEE) was performed to look for a cardiac source. Subsequent blood cultures were negative at this time but the patient continued to be symptomatic. The TEE was done on the 4th DOH and showed a 1 x 0.5 cm echodensity attached to an abandoned right ventricular (RV) ICD lead in the superior vena cava (SVC) as it entered into the right atrium (RA). The echodensity was concerning for a vegetation due to IE. ID consultation recommended removal of the abandoned lead with culture of the probable vegetation that may have served as a nidus for recurrent bacteremia. Levofloxacin therapy was continued and a new dialysis

Received 02/01/2019
Review began 02/06/2019
Review ended 02/27/2019
Published 03/01/2019

© Copyright 2019

Satish et al. This is an open access article distributed under the terms of the Creative Commons Attribution License CC-BY 3.0., which permits unrestricted use, distribution, and reproduction in any medium, provided the original author and source are credited.

How to cite this article

Satish M, Mumtaz M, Bittner M J, et al. (March 01, 2019) Stenotrophomonas maltophilia Endocarditis of an Implantable Cardioverter Defibrillator Lead. Cureus 11(3): e4165. DOI 10.7759/cureus.4165

catheter was placed on the 5th DOH with HD restarted. At this time, the patient became afebrile and reported symptomatic improvement. Despite a strong suspicion for IE by Duke criteria, fluorodeoxyglucose positron emission tomography (FDG PET) on the 6th DOH was non-diagnostic for differentiating infective etiology from thrombotic. Cardiothoracic surgery was consulted for removal of the abandoned lead for culture and planned to do so in coordination with her pending elective CABG procedure. In the interim, repeat blood cultures remained negative on the 7th DOH and the patient was stable and discharged on the 12th DOH with instructions to transition to oral levofloxacin until her CABG procedure, scheduled 18 days from discharge.

Unfortunately, the patient expired due to complications from cardiac arrest secondary to severe hypokalemia in the postoperative period after removal of the infected ICD lead and successful CABG. No vegetation could be appreciated on gross inspection of the removed ICD-lead and subsequent culture was negative for any growth, indicating a resolution of the IE over the one-month course of levofloxacin treatment since presentation.

Discussion

To our knowledge this is the second report of pacemaker- or ICD-lead IE due to *S. maltophilia*, and 46th case of IE due to *S. maltophilia* of any cause. By Duke criteria, the presence of two separate blood cultures for *S. maltophilia* (major criteria), and the patient's febrile presentation (minor criteria) alone made IE probable in this case. Despite a lack of typical physical exam findings, subsequent TEE evidence of a possible vegetation (major criteria) in the setting of recurrent bacteremia due to *S. maltophilia* in this patient strongly suggested IE. Furthermore, the patient experienced a rapid resolution of her fever on the 2nd DOH upon initiation of levofloxacin treatment with subsequent blood cultures being negative. As she was continued on levofloxacin for nearly a month, the clearance of the observed vegetation on the removed ICD-lead in addition to negative lead cultures suggested an excellent response to ongoing treatment.

Despite the successful resolution of IE noted in this case, IE due to *S. maltophilia* is associated with a high mortality rate (33%) in the previous cases reported [7]. Irrespective of complications that contributed to mortality, morbidity in general was higher in these cases with myocardial abscess, cerebral infarction, and congestive heart failure noted among 70 to 80% of these causes [7]. Early identification in this case may explain the lack of typical physical examination findings (e.g., Janeway lesions, Osler nodes, etc.) and preventing the progression to complications. Nevertheless, the presence of IE related to an abandoned lead from the patient's old ICD is a unique concern among the noted risk factors (Figure 1). In general, pacemaker- or ICD-lead related IE is a rare phenomenon and related to predisposing factors such as intravenous catheters, age, and diabetes mellitus [11-12]. In the case presented here, the patient's need for a permanent tunneled dialysis catheter provided an infectious nidus with recurrent bacteremia and the hematogenous spread of *S. maltophilia* to the abandoned ICD-lead. In the previous case of pacemaker-related IE due to *S. maltophilia*, the infection was initially recalcitrant to antibiotic therapy requiring removal of the entire pacemaker system before a successful antibiotic regimen. Notably, the patient was 19 years older (72-year-old) and had a history of intermittent antibiotic therapy for chronic middle and external otitis [10]. Furthermore, it has been shown that infection of an abandoned cardiac device lead requires aggressive management and is associated with an increased need for laser extraction compared to cardiac device infections without an abandoned lead [13]. Although complicating management, cardiac device lead extraction itself is associated with complication rates close to 3% and a mortality rate of 34% among these complications [14]. Therefore, the vulnerability to an infection with a pathogen like *S. maltophilia* must be assessed in committing to such implantable cardiac devices, where antibiotic therapy may be the only option. For example, recent evidence has implicated autoimmune disease as a predisposing factor for IE due to *S. maltophilia* [15].

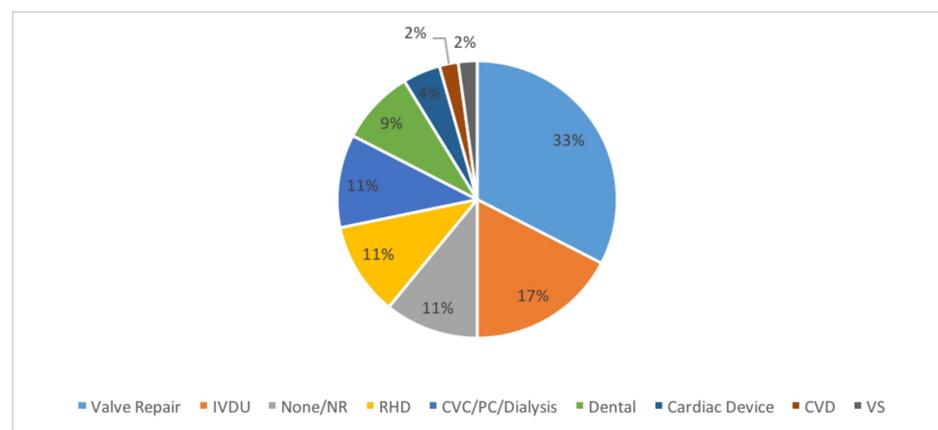

FIGURE 1: Risk Profile in Infective Endocarditis due to *Stenotrophomonas maltophilia*.

Risk factors noted in cases of infective endocarditis due to *Stenotrophomonas maltophilia* (n = 46 cases) by percent weight. Adapted and updated from Subhani et al. [7].

Valve Repair - Cardiac valve repair; RHD - Rheumatic heart disease; Cardiac Device - Pacemaker/ICD; IVDU - Intravenous drug use; CVC/PC/dialysis - Central venous catheter/peripheral catheter/dialysis; CVD - Collagen vascular disease; Dental - Dental treatment; VS - Ventriculoatrial shunt; None/NR - No risk/not reported.

Previously, the rapid response to antimicrobial treatment of *S. maltophilia* caused IE has been noted with fluoroquinolone monotherapy. Fluoroquinolone monotherapy has been found to have comparable efficacy to trimethoprim-sulfamethoxazole (TMP-SMX) but is associated with rapid development of resistance upon use [16-17]. Fluoroquinolones are known to have bactericidal activity against *S. maltophilia* compared to the bacteriostatic activity of TMP-SMX [18-19]. Although TMP-SMX is considered the first-line choice for *S. maltophilia* infections, its use was contraindicated due to this patient's ESRD. Her repeat response to levofloxacin was a very fortunate outcome with a recurrent monomicrobial *S. maltophilia* infection. Given that antimicrobial treatment directed against *S. maltophilia* has been a challenge due to intrinsic resistance to several classes of antibiotics, evidence of repeat resolution with levofloxacin monotherapy is rare. Given the common occurrence of nosocomial infections with *S. maltophilia* on medical devices, it is necessary to note that the prompt removal of infected foreign material is also critical if feasible. Nevertheless, the early identification of this infection with this pathogen and evaluation of its antibiotic susceptibility was most likely responsible for the success in this case, especially considering the patient's risk profile.

Conclusions

With the growing emergence of nosocomial infections due to *S. maltophilia* due to intrinsic antibiotic resistance, IE is a rare but serious concern fraught with significant morbidity and mortality. The case reported here is among a limited set of cases illustrating the timely identification and medical management of IE caused by *S. maltophilia*.

Additional Information

Disclosures

Human subjects: Consent was obtained by all participants in this study. **Conflicts of interest:** In compliance with the ICMJE uniform disclosure form, all authors declare the following: **Payment/services info:** All authors have declared that no financial support was received from any organization for the submitted work. **Financial relationships:** All authors have declared that they have no financial relationships at present or within the previous three years with any organizations that might have an interest in the submitted work. **Other relationships:** All authors have declared that there are no other relationships or activities that could appear to have influenced the submitted work.

References

- Denton M, Kerr KG: Microbiological and clinical aspects of infection associated with *Stenotrophomonas maltophilia*. *Clin Microbiol Rev*. 1998, 11:57-80. [10.1128/CMR.11.1.57](https://doi.org/10.1128/CMR.11.1.57)
- del Toro MD, Rodriguez-Bano J, Herrero M, et al.: Clinical epidemiology of *Stenotrophomonas maltophilia* colonization and infection: a multicenter study. *Medicine*. 2002, 81:228-239. [10.1097/00005792-200205000-00006](https://doi.org/10.1097/00005792-200205000-00006)
- Xun M, Zhang Y, Li BL, Wu M, Zong Y, Yin YM: Clinical characteristics and risk factors of infections caused by *Stenotrophomonas maltophilia* in a hospital in northwest China. *J Infect Dev Ctries*. 2014, 8:1000-1005. [10.3855/jidc.4236](https://doi.org/10.3855/jidc.4236)
- Looney WJ, Narita M, Muhlemann K: *Stenotrophomonas maltophilia*: an emerging opportunist human pathogen. *Lancet Infect Dis*. 2009, 9:312-323. [10.1016/S1473-3099\(09\)70083-0](https://doi.org/10.1016/S1473-3099(09)70083-0)
- Tsioudras S, Pittet D, Carmeli Y, Eliopoulos G, Boucher H, Harbarth S: Clinical implications of *Stenotrophomonas maltophilia* resistant to trimethoprim-sulfamethoxazole: a study of 69 patients at 2 university hospitals. *Scand J Infect Dis*. 2000, 32:651-656. [10.1080/003655400459577](https://doi.org/10.1080/003655400459577)
- Pien CJ, Kuo HY, Chang SW, Chen PR, Yeh HW, Liu CC, Liou ML: Risk factors for levofloxacin resistance in *Stenotrophomonas maltophilia* from respiratory tract in a regional hospital. *J Microbiol Immunol Infect*. 2015, 48:291-295. [10.1016/j.jmii.2013.09.005](https://doi.org/10.1016/j.jmii.2013.09.005)
- Subhani S, Patnaik AN, Barik R, Nemani L: Infective endocarditis caused by *Stenotrophomonas maltophilia*: a report of two cases and review of literature. *Indian Heart J*. 2016, 68:S267-S270. [10.1016/j.ihj.2015.07.048](https://doi.org/10.1016/j.ihj.2015.07.048)
- Jayasundera M, Piyasiri D, Ranasinghe R, Sathanandan P, Ulwisha G: Challenges in diagnosis and management of infective endocarditis by *Stenotrophomonas maltophilia*: a case report of an unusual nosocomial infection. *Sri Lankan J Infect Dis*. 2018, 8:133-136. [10.4038/slijid.v8i2.8223](https://doi.org/10.4038/slijid.v8i2.8223)
- Shah S, King M, Rose L: Medical management of endocarditis caused by *Stenotrophomonas maltophilia*: a case report. [Epub ahead of print]. *J Pharm Pract*. 2018, [10.1177/0897190018764957](https://doi.org/10.1177/0897190018764957)
- Takigawa M, Noda T, Kurita T, et al.: Extremely late pacemaker-infective endocarditis due to *Stenotrophomonas maltophilia*. *Cardiology*. 2008, 110:226-229. [10.1159/000112404](https://doi.org/10.1159/000112404)
- Vilacosta I, Zamorano J, Camino A, San Roman JA, Rollan MJ, Pinto A: Infected transvenous permanent pacemakers: role of transesophageal echocardiography. *Am Heart J*. 1993, 125:905-906. [10.1016/0002-8703\(93\)90194-E](https://doi.org/10.1016/0002-8703(93)90194-E)

12. Voet JG, Vandekerckhove YR, Muyltermans LL, Missault LH, Matthys LJ: Pacemaker lead infection: report of three cases and review of the literature. *Heart*. 1999, 81:88-91. [10.1136/hrt.81.1.88](https://doi.org/10.1136/hrt.81.1.88)
13. Boyle TA, Uslan DZ, Prutkin JM, et al.: Impact of abandoned leads on cardiovascular implantable electronic device infections: a propensity matched analysis of MEDIC (multicenter electrophysiologic device infection cohort). *JACC Clin Electrophysiol*. 2018, 4:201-208. [10.1016/j.jacep.2017.09.178](https://doi.org/10.1016/j.jacep.2017.09.178)
14. Sood N, Martin DT, Lampert R, Curtis JP, Parzynski C, Clancy J: Incidence and predictors of perioperative complications with transvenous lead extractions. [Epub ahead of print]. *Circ Arrhythm Electrophysiol*. 2018, 11:[10.1161/circep.116.004768](https://doi.org/10.1161/circep.116.004768)
15. Carrillo-Córdova JR, Amezcua-Guerra LM: Autoimmunity as a possible predisposing factor for *Stenotrophomonas maltophilia* endocarditis. *Arch Cardiol Mex*. 2012, 82:204-207. [10.1016/j.acmx.2012.05.001](https://doi.org/10.1016/j.acmx.2012.05.001)
16. Ko J-H, Kang C-I, Cornejo-Juárez P, et al.: Fluoroquinolones versus trimethoprim-sulfamethoxazole for the treatment of *Stenotrophomonas maltophilia* infections: a systematic review and meta-analysis. [Epub ahead of print]. *Clin Microbiol Infect*. 2018, [10.1016/j.cmi.2018.11.008](https://doi.org/10.1016/j.cmi.2018.11.008)
17. Wang YL, Scipione MR, Dubrovskaya Y, Papadopoulos J: Monotherapy with fluoroquinolone or trimethoprim-sulfamethoxazole for treatment of *Stenotrophomonas maltophilia* infections. *Antimicrob Agents Chemother*. 2014, 58:176-182. [10.1128/AAC.01524-13](https://doi.org/10.1128/AAC.01524-13)
18. Weiss K, Restieri C, De Carolis E, Laverdière M, Guay H: Comparative activity of new quinolones against 326 clinical isolates of *Stenotrophomonas maltophilia*. *J Antimicrob Chemother*. 2000, 45:363-365. [10.1093/jac/45.3.363](https://doi.org/10.1093/jac/45.3.363)
19. Dignani MC, Graziutti M, Anaissie E: *Stenotrophomonas maltophilia* infections. *Semin Respir Crit Care Med*. 2003, 24:89-98. [10.1055/s-2003-37920](https://doi.org/10.1055/s-2003-37920)