

Extreme Lateral Interbody Fusion Complicated by Fungal Osteomyelitis: Case Report and Quick Review of the Literature

Ronen Blecher¹, Emre Yilmaz², Marc Moisi³, Rod J. Oskouian⁴, Jens Chapman⁵

1. Orthopedic Department, Assaf Harofeh, Affiliated to the Sackler School of Medicine, Tel Aviv University, Israel 2. Swedish Medical Center, Swedish Neuroscience Institute, Seattle, USA 3. Neurosurgery, Wayne State University School of Medicine., Detroit, USA 4. Neurosurgery, Swedish Neuroscience Institute, Seattle, USA 5. Orthopedics Spine Surgery, Swedish Neuroscience Institute, Seattle, USA

Corresponding author: Ronen Blecher, roblecher@gmail.com

Abstract

The authors describe a 67-year-old man with a prior history of alcohol abuse who presented with a complaint of worsening low back pain. Four months prior to his presentation, the patient had undergone extreme lateral interbody fusion (XLIF) of his lumbar 3-4 segment for the treatment of his chronic low back and legs pain. Imaging revealed a loosening of his interbody fusion implant on top of his prior lumbar spine instrumentation. In surgery, the removal of his loose implant was followed by decompression, the stabilization of the collapsed segment, and the implant of antibiotic-impregnated polymethyl-methacrylate (PMMA) spacer and beads. At a later stage, the patient underwent an interbody fusion of the affected segment as well as a segmental fusion from T10 to his pelvis. Whereas all aerobes and anaerobes stains were negative for organisms, multiple fungal smears from the failed segment were positive for yeast, and the patient was placed on oral fluconazole. Infections complicating the surgical site of interbody fusions performed by minimally invasive techniques are rare. To the best of our knowledge and after reviewing the literature, this is the first report of an extreme lateral interbody fusion implant complicated by fungal osteomyelitis.

Categories: Infectious Disease, Neurosurgery

Keywords: spinal infection, osteomyelitis, xlif, fungal infection

Introduction

Minimally invasive surgery (MIS) has substantially evolved in recent years, allowing both decompression and stabilization in a variety of conditions affecting the spine [1]. Among the reported advantages of MIS over the traditional open approach is the lower incidence of surgical site infections (SSI), with some reports citing an almost six-fold decrease in the likelihood of acquiring SSI with the former [2]. Regardless of approach, the most commonly cultured pathogen remains *Staphylococcus aureus*, affecting more than 50% of all postoperative spine infections [3]. Here, we present a case in which interbody fusion performed using a lateral MIS approach was complicated by fungal osteodiscitis, leading to a septic loosening of the implant.

Case Presentation

History and physical examination

A 67-year-old male presented to the emergency department with complaints of worsening low back pain and a progressive inability to ambulate as well as to maintain an upright posture. No complaints of fever or bowel and bladder dysfunction were noted. The patient's past medical history was positive for alcohol abuse and pancreatitis, as well as chronic low back and bilateral leg pain. Relevant past surgical history was positive for prior L4-S1 posterior and interbody fusion performed in 2012 and a recent extreme lateral interbody fusion (XLIF) of L3-4, performed four months prior to his presentation for adjacent segment degeneration and stenosis. The physical exam revealed diffuse weakness, rated 3-4/5 of all bilateral lower extremity key muscles. The workup to rule out infection, including white blood cell count, C-reactive protein (CRP), and erythrocyte sedimentation rate (ESR), was negative. Initial diagnostic imaging consisting of a lumbar x-ray showed that the L3-4 implanted cage has developed significant cavitation around it. In addition, new compression fractures were noted at the vertebral bodies of L1 and L2 (Figure 1).

Received 05/13/2018
Review began 05/15/2018
Review ended 05/29/2018
Published 05/31/2018

© Copyright 2018

Blecher et al. This is an open access article distributed under the terms of the Creative Commons Attribution License CC-BY 3.0., which permits unrestricted use, distribution, and reproduction in any medium, provided the original author and source are credited.

How to cite this article

Blecher R, Yilmaz E, Moisi M, et al. (May 31, 2018) Extreme Lateral Interbody Fusion Complicated by Fungal Osteomyelitis: Case Report and Quick Review of the Literature. *Cureus* 10(5): e2719. DOI 10.7759/cureus.2719

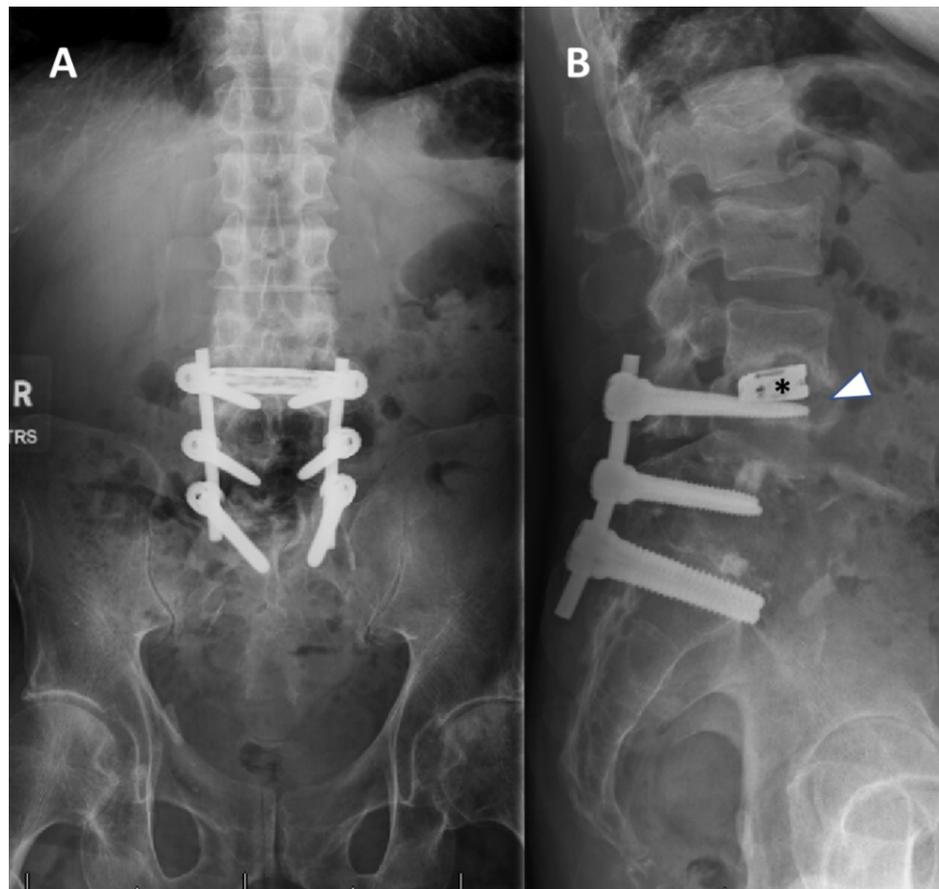

FIGURE 1: Pre-op AP (A) and lateral (B) lumbar X-rays

A previously placed XLIF cage (black asterisk) in the L3-4 disc space is surrounded by a well-demarcated cavitation (white arrowhead).

XLIF: extreme lateral interbody fusion; AP: antero-posterior

Lumbar magnetic resonance imaging (MRI) with contrast demonstrated diffuse edema and enhancement of the L3 and L4 vertebral bodies, strengthening possible infection as the primary etiologic mechanism (Figure 2). Finally, abdominal and pelvic computed tomography (CT) for ruling out a possible intra-abdominal involvement was negative.

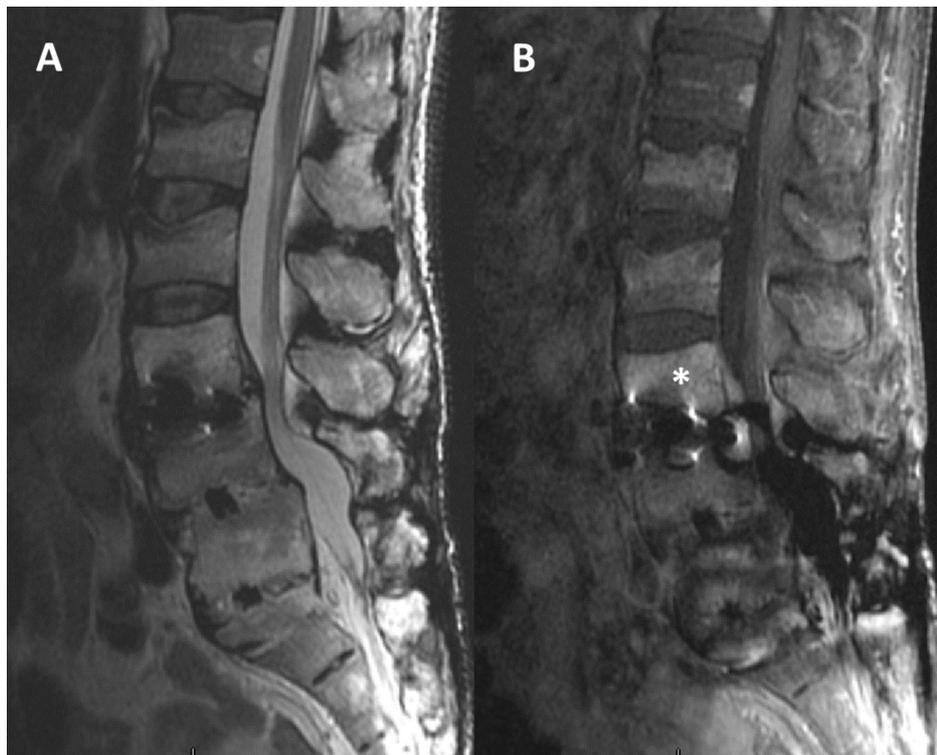

FIGURE 2: Pre-op lumbar MRI (A,T2 sequence; B, contrast)

In addition to adjacent spinal stenosis noted in the T2 sequence (left), the L3 vertebral body shows increased contrast uptake (white asterisk), highly suggestive of infection.

MRI: magnetic resonance imaging

Surgical treatment and postoperative course

In light of the acute infection resulting in segmental instability, the patient was planned for a two-stage intervention. In the first stage, removal of his existing L4-S1 posterior hardware was followed by spinal canal decompression, which allowed the retrieval of the loose L3-4 interbody loose implant as well as multiple tissue samples for culture and pathology. Spinal stabilization was achieved by placing antibiotic-impregnated temporary polymethyl-methacrylate (PMMA) spacer in the L3-4-disc space and posterior spinal instrumentation from L2 to S1 (Figure 3).

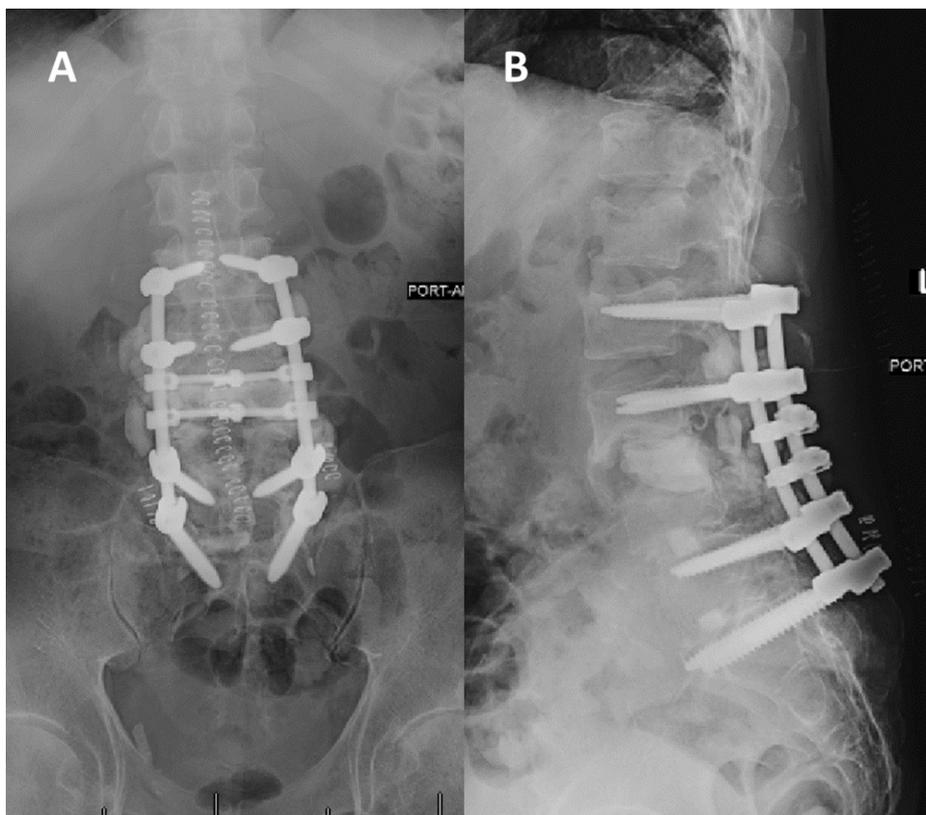

FIGURE 3: Postoperative lumbar AP (A) and lateral (B) X-rays

Removing of the existing hardware, including the L3-4 XLIF, was followed by instrumentation from L2-S1 and the placement of a cement spacer in the L3-4 disc space.

XLIF: extreme lateral interbody fusion; AP: antero-posterior

In addition, the placement of antibiotic-impregnated PMMA beads allowed for the optimization of local control of the infection, whereas intravenous empirically administered ceftriaxone and vancomycin enabled systemic control. Specimens taken intraoperatively for aerobes and anaerobes cultures and gram stain were negative. Surprisingly, several separate fungus smears have yielded yeast, resulting in adjusting treatment to oral fluconazole only.

Following the uneventful surgery, the patient's back pain and ambulation had progressively improved and the patient was discharged home. The complete resolution of his symptoms as well as persistently negative CRP and ESR at ambulatory follow-up suggested that his infection had resolved. Four months after the first stage, the patient was taken back to the operating room for a planned second stage. The removal of the PMMA spacer and beads and irrigation was followed by a definite fusion of both the L3-4 segment as well as from T10 to his pelvis (Figure 4).



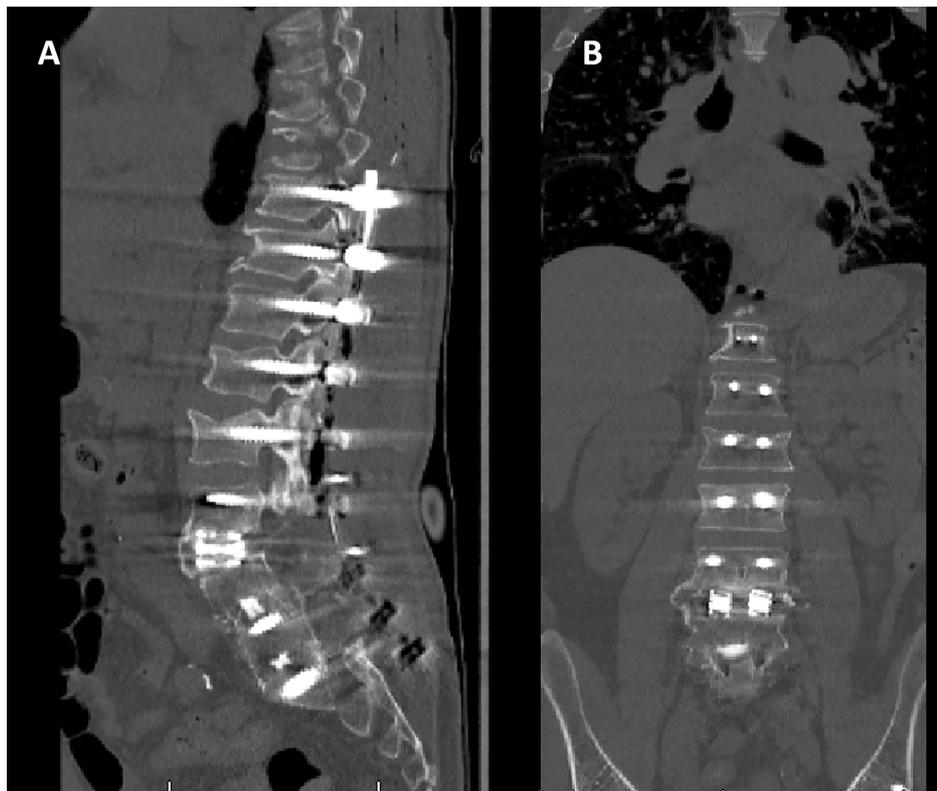

FIGURE 4: Coronal (A) and sagittal (B) CT images of the lumbar spine following the second stage

The temporary PMMA spacer was replaced by an interbody fusion and the previous instrumentation extended to T10 and to the pelvis.

PMMA: polymethyl-methacrylate; CT: computed tomography

Discussion

Interbody fusion with a cage performed by the extreme lateral approach (XLIF) has become popular in recent years for the treatment of various degenerative, traumatic, and deformity conditions affecting the spine. Similar to other MIS techniques, the procedure is not without risk, with the most commonly reported complications being neurological deficits and anterior thigh pain [4]. Surgical site infection (SSI) is yet another possible major complication, often demanding a revision surgery and a prolonged hospital stay. While the incidence of SSI in open approaches has been estimated to be between 1.9% and 5.5% [5-6], MIS has been associated with a six-fold rate decrease [2]. A study looking specifically at the infections rate associated with the lateral approach found comparable low infections rates, with 0.27% and 0.14% rates of superficial and deep wound infections, respectively [7].

The most common pathogen to cause deep infection and vertebral osteomyelitis following spinal instrumentation is *Staphylococcus aureus* followed by *Escherichia coli* and *Enterococcus faecalis* [3]. Fungal infections of the spine are uncommon, usually affecting patients who are immunocompromised secondary to diabetes mellitus, chemotherapy, chronic corticosteroid use, or malnutrition. Fungal vertebral osteomyelitis following spinal surgery is an extremely rare occurrence, requiring a high clinical index of suspicion as one-third of patients with candida-related spondylitis lack fever and lab tests are usually non-specific [8].

Conclusions

In this case, a history of chronic alcohol abuse with relative malnutrition probably played a role in the patient's pathogenesis, leading to the extremely rare occurrence of fungal osteomyelitis following an MIS lateral approach intervertebral fusion. In conclusion, we suggest that in the presence of the above-mentioned patient-related risk factors, a fungal infection should be considered in the differential diagnosis, regardless of the approach and extent used.

Additional Information

Disclosures

Human subjects: Consent was obtained by all participants in this study. **Conflicts of interest:** In compliance with the ICMJE uniform disclosure form, all authors declare the following: **Payment/services info:** All authors have declared that no financial support was received from any organization for the submitted work. **Financial relationships:** All authors have declared that they have no financial relationships at present or within the previous three years with any organizations that might have an interest in the submitted work. **Other relationships:** All authors have declared that there are no other relationships or activities that could appear to have influenced the submitted work.

References

1. Mobbs RJ, Phan K, Malham G, Seex K, Rao PJ: Lumbar interbody fusion: techniques, indications and comparison of interbody fusion options including PLIF, TLIF, MI-TLIF, OLIF/ATP, LLIF and ALIF. *J Spine Surg.* 2015, 1:2-18. [10.3978/j.issn.2414-469X.2015.10.05](https://doi.org/10.3978/j.issn.2414-469X.2015.10.05)
2. Ee WW, Lau WL, Yeo W, Von Bing Y, Yue WM: Does minimally invasive surgery have a lower risk of surgical site infections compared with open spinal surgery?. *Clin Orthop Relat Res.* 2014, 472:1718-1724. [10.1007/s11999-013-3158-5](https://doi.org/10.1007/s11999-013-3158-5)
3. Gerometta A, Rodriguez Olaverri JC, Bitan F: Infections in spinal instrumentation. *Int Orthop.* 2012, 36:457-464. [10.1007/s00264-011-1426-0](https://doi.org/10.1007/s00264-011-1426-0)
4. Epstein NE: Non-neurological major complications of extreme lateral and related lumbar interbody fusion techniques. *Surg Neurol Int.* 2016, 22:S656-S659. [10.4103/2152-7806.191071](https://doi.org/10.4103/2152-7806.191071)
5. Olsen MA, Nepple JJ, Riew KD, Lenke LG, Bridwell HB, Mayfield J, Fraser VJ: Factors for surgical site infection following orthopaedic spinal operations. *J Bone Joint Surg Am.* 2008, 90:62-69. [10.2106/JBJS.F.01515](https://doi.org/10.2106/JBJS.F.01515)
6. Picada R, Winter RB, Lonstein JE, Denis F, Pinto MR, Smith MD, Perra JH: Postoperative deep wound infection in adults after posterior lumbosacral spine fusion with instrumentation: incidence and management. *J Spinal Disord.* 2000, 13:42-45. [10.1097/00002517-200002000-00009](https://doi.org/10.1097/00002517-200002000-00009)
7. Uribe JS, Deukmedjian AR: Visceral, vascular, and wound complications following over 13,000 lateral interbody fusions: a survey study and literature review. *Eur Spine J.* 2015, 24:386-396. [10.1007/s00586-015-3806-4](https://doi.org/10.1007/s00586-015-3806-4)
8. Cho K, Lee SH, Kim ES, Eoh W: Candida parapsilosis spondylodiscitis after lumbar discectomy. *J Korean Neurosurg Soc.* 2010, 47:295-297. [10.3340/jkns.2010.47.4.295](https://doi.org/10.3340/jkns.2010.47.4.295)