

Myelopathy Improvement Following Removal of Cervical Sublaminar Wiring

Hurtis J. Tullos¹, Robert G. Briggs¹, Andrew K. Conner¹, Allison E. Williams¹, John B. Maxwell¹, Michael D. Martin¹

1. Department of Neurosurgery, University of Oklahoma Health Sciences Center

Corresponding author: Robert G. Briggs, robert-briggs@ouhsc.edu

Abstract

Posterior cervical wiring has been used by spine surgeons in fixation procedures for patients with spinal instability. It is historically considered an effective method of treating cervical instability with a low risk of complications leading to neurological deterioration. We experienced a case of delayed neurological decline associated with myelopathy, lower extremity spasticity, and associated syringomyelia secondary to instrumentation failure and resultant sublaminar wire protrusion into the cervical spinal cord. In the present case, the construct was removed and the patient underwent a durotomy repair and a posterior fusion of cervical levels 1 and 2 via screw placement under image guidance with a subsequent functional improvement back to baseline. We report this case and review the literature on the complications associated with cervical wire fusion and the methods of minimizing these risks.

Categories: Neurosurgery

Keywords: cervical spine, sublaminar wire, wire complication, cervical myelopathy

Introduction

Posterior cervical wiring was first introduced by Hadra in treatment for patients with Pott's disease in 1891, and several variants of the technique have since been introduced [1-4]. Although largely supplanted by the use of different forms of rigid fixation, this technique is still a useful tool in the spinal surgeon's armamentarium. The risks, including cable migration and neurological decline, are relatively low but certainly present [5-6]. We report a case of myelopathy associated with syringomyelia secondary to instrumentation failure and sublaminar wire protrusion into the cervical spinal cord and review literature regarding this complication.

Case Presentation

A 78-year-old man with a history of cervical fracture repaired via sublaminar wiring following a motorcycle collision in 2006 presented to our service with complaints of progressive paresthesias and difficulty picking up items with his left arm. Associated symptoms included intermittent left leg jerks. No triggers, aggravating factors, or alleviating factors were identified. His symptoms began approximately five years after the original operation.

At his initial presentation, the patient was found to have pseudoarthrosis at the initial cervical repair site, spasticity of the left lower extremity, and diffuse weakness of the left upper extremity to the point that he was only able to overcome gravity (i.e. graded 3/5). The patient was also found to exhibit pronator drift of the left upper extremity on examination. The patient's right upper and lower extremities were neurologically intact. Reflexes were 2+ throughout, and his sensorium was normal on exam. A cervical computed tomography (CT) scan without contrast demonstrated sublaminar wiring between C1 and C2 with the encroachment of the upper cervical wire into the spinal canal with concern for dural and cord penetration as shown in Figure 1. A magnetic resonance imaging (MRI) scan of his cervical spine confirmed dural and cord penetration by the wire associated with an eccentric left-sided syrinx at C2 as shown in Figure 2. A pseudomeningocele can also be seen.

Received 12/29/2017
Review began 01/03/2018
Review ended 02/11/2018
Published 02/14/2018

© Copyright 2018
Tullos et al. This is an open access article distributed under the terms of the Creative Commons Attribution License CC-BY 3.0., which permits unrestricted use, distribution, and reproduction in any medium, provided the original author and source are credited.

How to cite this article

Tullos H J, Briggs R G, Conner A K, et al. (February 14, 2018) Myelopathy Improvement Following Removal of Cervical Sublaminar Wiring. Cureus 10(2): e2191. DOI 10.7759/cureus.2191

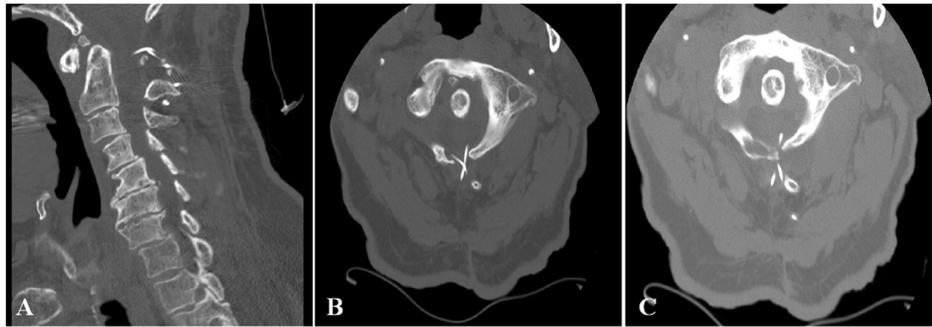

FIGURE 1: Preoperative Cervical CT Scan

Cervical computed tomographic (CT) scan without contrast demonstrating sublaminar wiring in (A) sagittal and (B, C) axial views. On inspection, it appears as if the upper cervical wiring has encroached into the spinal canal with concern for dural and cord penetration.

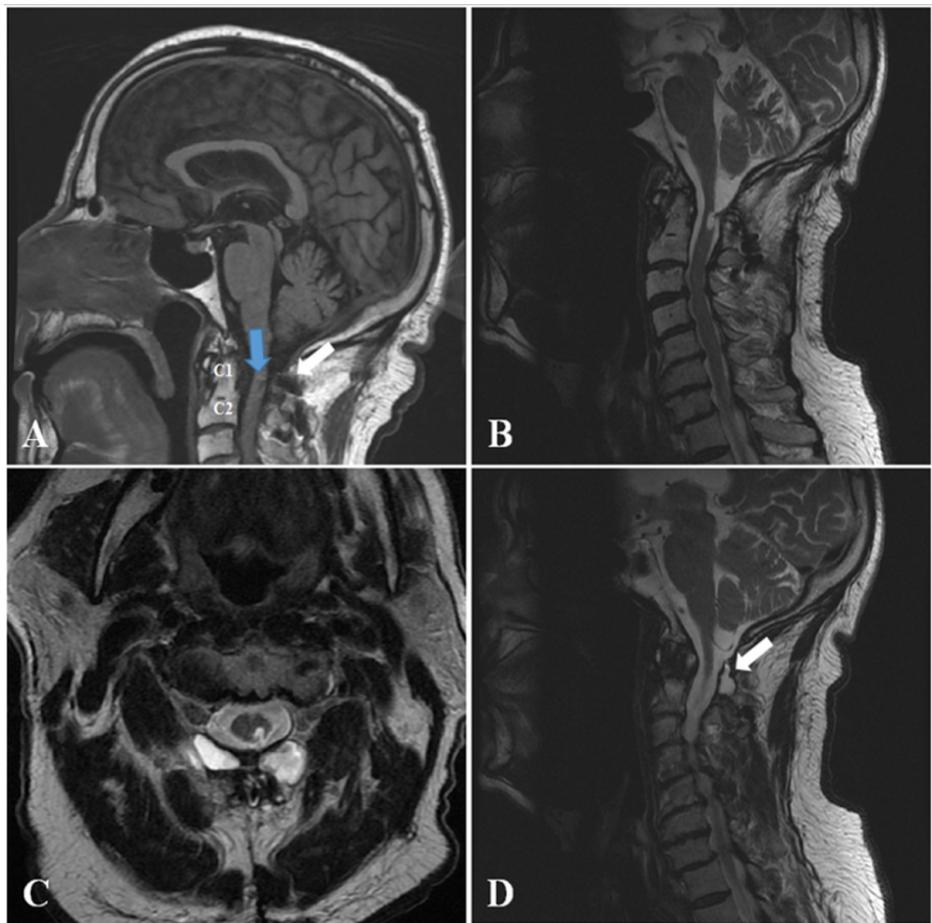

FIGURE 2: Preoperative Cervical MRI Scan

Preoperative magnetic resonance imaging (MRI) scan demonstrating T1 and T2 changes in the cervical spinal canal. (A) T1-weighted non-contrast image of the cervical spinal cord demonstrating a pseudomeningocele (white arrow) and intensity change in the cord between levels C1 and C2 (blue arrow). T2-weighted non-contrast imaging also demonstrates the syrinx accompanying wire encroachment in (B) sagittal and (C) axial views. (D) T2-weighted non-contrast imaging re-demonstrating the pseudomeningocele (arrow) in this patient.

The patient underwent operative removal of the broken sublaminar wires, repair of the durotomy, and posterior fusion with C1 lateral mass screws, C2 pars interarticularis screws, and rods. Image guidance was used for screw placement. Intraoperatively, spinal fluid was noted to be coming from areas not immediately adjacent to the dura. Dissection was continued until all potential sources of leakage were repaired and all

wiring from the previous operation was accounted for and removed. Intraoperative and postoperative imaging showed proper hardware placement (Figure 3).



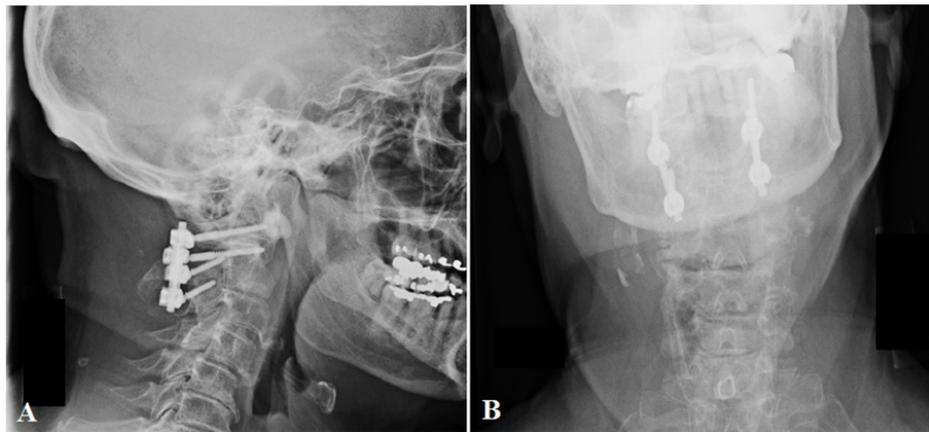

FIGURE 3: Postoperative X-ray Scans

Postoperative X-rays (A, B) demonstrating removal of the sublaminar wires and proper hardware placement with fusion of cervical levels C1 and C2. Fusion was achieved using C1 lateral mass screws, C2 pars interarticularis screws, and rods.

Following surgery, the patient was discharged to a rehabilitation center for continued intensive physical and occupational therapy. At his six-month follow-up visit, examination of the patient's left upper extremity revealed nearly normal strength (4+/5). His previously described dysesthesias had improved, and he denied continued lower extremity spasms. He reported a return to baseline function at his yearly follow-up visit.

Discussion

In this study, we present a case where sublaminar wiring for cervical stabilization resulted in myelopathy secondary to cord penetration by one of the failed wires. The reported risks of using sublaminar wiring vary considerably in the literature. In one study, there were no reported wire failures in a case series of 245 patients [7]. In a second study, five patients experienced neurological decline following cervical fixation with sublaminar wiring, corresponding to an overall complication rate of 7% [8]. The neurologic decline in this series of patients was associated with anterior bowing of the wires following fixation [8]. In reviewing the literature, we found two cases specifically involving transdural intramedullary migration of sublaminar wires [9-10]. In the first case report, intramedullary migration of a broken wire fragment occurred following occiput to C2 cervical fixation [9]. In the second case report, cervical transdural herniation occurred through an iatrogenic durotomy from a fractured sublaminar wire [10].

Conclusions

The technique of sublaminar wire passage for spinal fixation is not without the risk of neurological decline. Our case illustrates the importance of imaging, especially in the setting of new, unexplained neurological deficits as previously stable constructs can fail. This case also demonstrates that reoperation for correction in these rare cases may be beneficial since patients may have the potential to improve following the removal of the compromised device.

Additional Information

Disclosures

Human subjects: Consent was obtained by all participants in this study. **Conflicts of interest:** In compliance with the ICMJE uniform disclosure form, all authors declare the following: **Payment/services info:** All authors have declared that no financial support was received from any organization for the submitted work. **Financial relationships:** All authors have declared that they have no financial relationships at present or within the previous three years with any organizations that might have an interest in the submitted work. **Other relationships:** All authors have declared that there are no other relationships or activities that could appear to have influenced the submitted work.

References

1. Brattström H, Granholm L: Atlanto-axial fusion in rheumatoid arthritis: a new method of fixation with wire and bone cement. *Acta Orthop Scand.* 1976, 47:619–628. [10.3109/17453677608988748](https://doi.org/10.3109/17453677608988748)
2. Brooks AL, Jenkins EB: Atlanto-axial arthrodesis by the wedge compression method. *J Bone Joint Surg Am.*

- 1978, 60:279–84.
3. Hadra BE: The classic: Wiring of the vertebrae as a means of immobilization in fracture and Potts' disease . Clin Orthop Relat Res. 1975, 112:4-8.
 4. Menendez JA, Wright NM: Techniques of posterior C1-C2 stabilization. Neurosurgery. 2007, 60:S1-103–S1-111. [10.1227/01.NEU.0000249220.50085.E4](https://doi.org/10.1227/01.NEU.0000249220.50085.E4)
 5. Watts C, Smith H, Knoller N: Risks and cost-effectiveness of sublaminar wiring in posterior fusion of cervical spine trauma. Surg Neurol. 1993, 40:457–60. [10.1016/0090-3019\(93\)90047-5](https://doi.org/10.1016/0090-3019(93)90047-5)
 6. Li H, Lou J, Liu H: Migration of titanium cable into spinal cord and spontaneous C2 and C3 fusion: case report of possible causes of fatigue failure after posterior atlantoaxial fixation. Medicine. 2016, 95:1-4. [10.1097/md.0000000000005744](https://doi.org/10.1097/md.0000000000005744)
 7. Songer MN, Spencer DL, Meyer PR Jr, Jayaraman G: The use of sublaminar cables to replace Luque wires . Spine (Phila Pa 1976). 1991, 16:S418-21.
 8. Geremia GK, Kim KS, Cerullo L, Calenoff L: Complications of sublaminar wiring. Surg Neurol. 1985, 23:629-35. [10.1016/0090-3019\(85\)90017-5](https://doi.org/10.1016/0090-3019(85)90017-5)
 9. Fraser AB, Sen C, Casden AM, et al.: Cervical transdural intramedullary migration of a sublaminar wire. A complication of cervical fixation. Spine (Phila Pa 1976). 1994, 19:456–59.
 10. Dunn V, Smoker WR, Menezes AH: Transdural herniation of the cervical spinal cord as a complication of a broken fracture-fixation wire. AJNR Am J Neuroradiol. 1987, 8:724–26.